

# Single nodular recurrence on the left liver lobe after previous right hepatectomy: treatment with TATO

Physician: Dr. Pablo Navarro Vergara

Location: Hospital Universitario de Puerto Real - Cádiz, Spain



## CLINICAL CASE

Man 55 years old with cirrhosis and HCV. Patient with previous right hepatectomy due to hepatocarcinoma (HCC) presenting a single nodular recurrence of 3 cm in the left lobe.



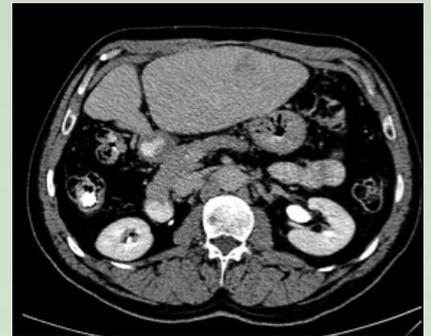

CT image Pre-Ablation

## PROCEDURE

Ablation procedure for 15 minutes using 35 W with an antenna 14G. Ablation surface 38x60 mm.w.



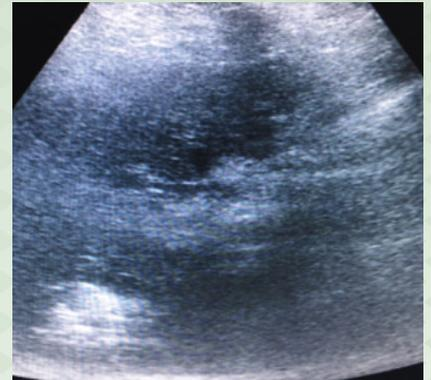

US Image during the ablation procedure

## FOLLOW UP/ CONCLUSION

CT scan after four weeks of the intervention let us observed complete ablation of the lesion with good clinical evolution.



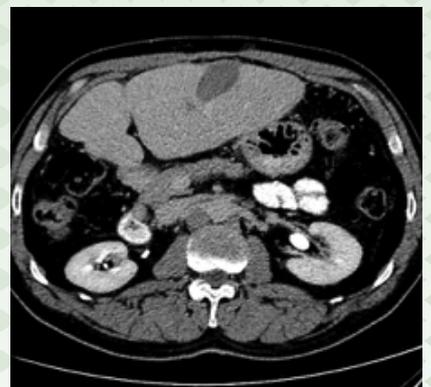

4 weeks Follow-up CT Image

## PRODUCTS USED

1 unit of TATOpro 14G, 15 cm.

TATO and TATOpro are a trademark of Biomedical srl.  
TATO and TATOpro are manufactured by Biomedical and exclusively distributed by Terumo Europe NV in EMEA region.  
Please contact your Terumo local sales representative for more information.

<https://www.terumo-europe.com/en-emea/Treat-liver-cancer-with-Terumo-2018>

byagency

PUSHING BOUNDARIES

**TERUMO**  
INTERVENTIONAL  
SYSTEMS